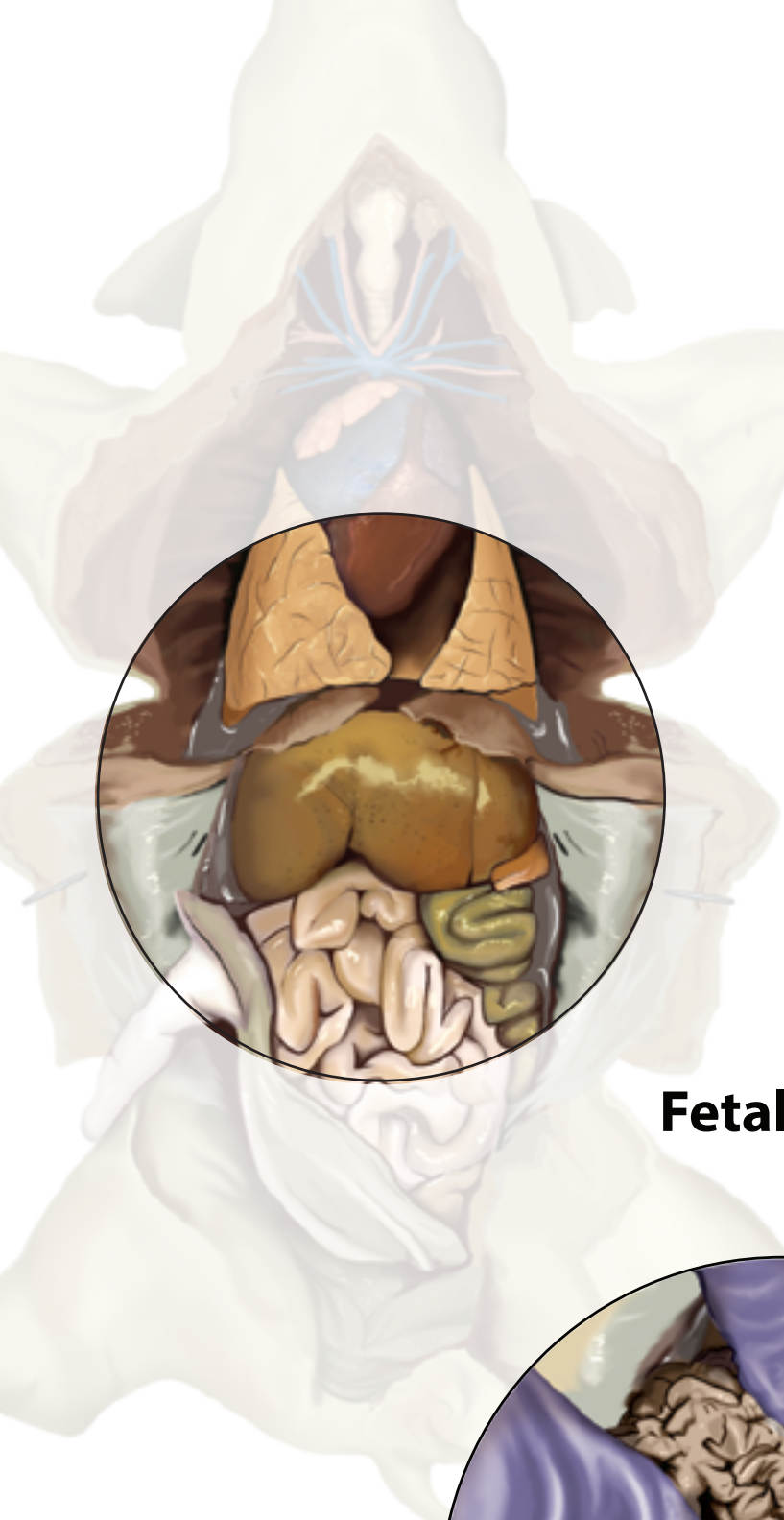




ward's
science+

Fetal Pig Visual Dissection Guide

Illustrated by Leah Hofgesang



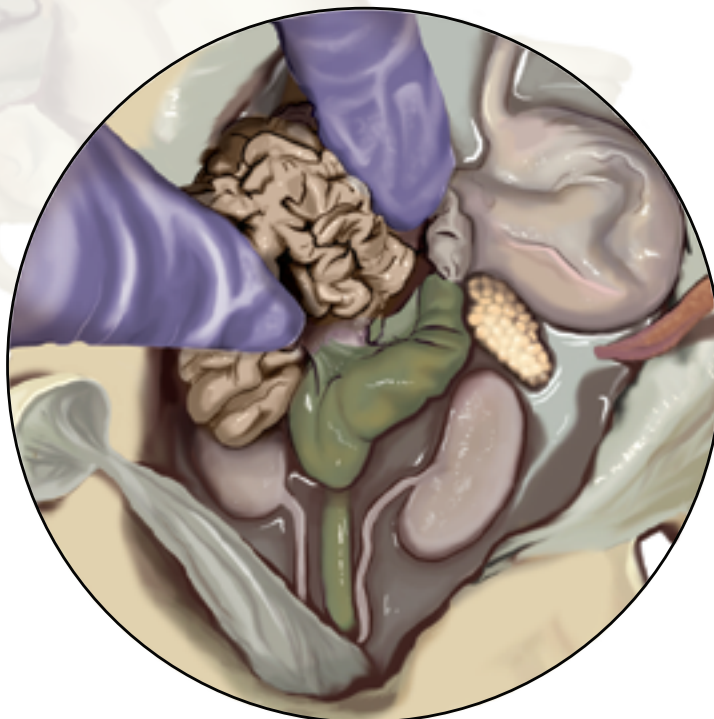

Orientation



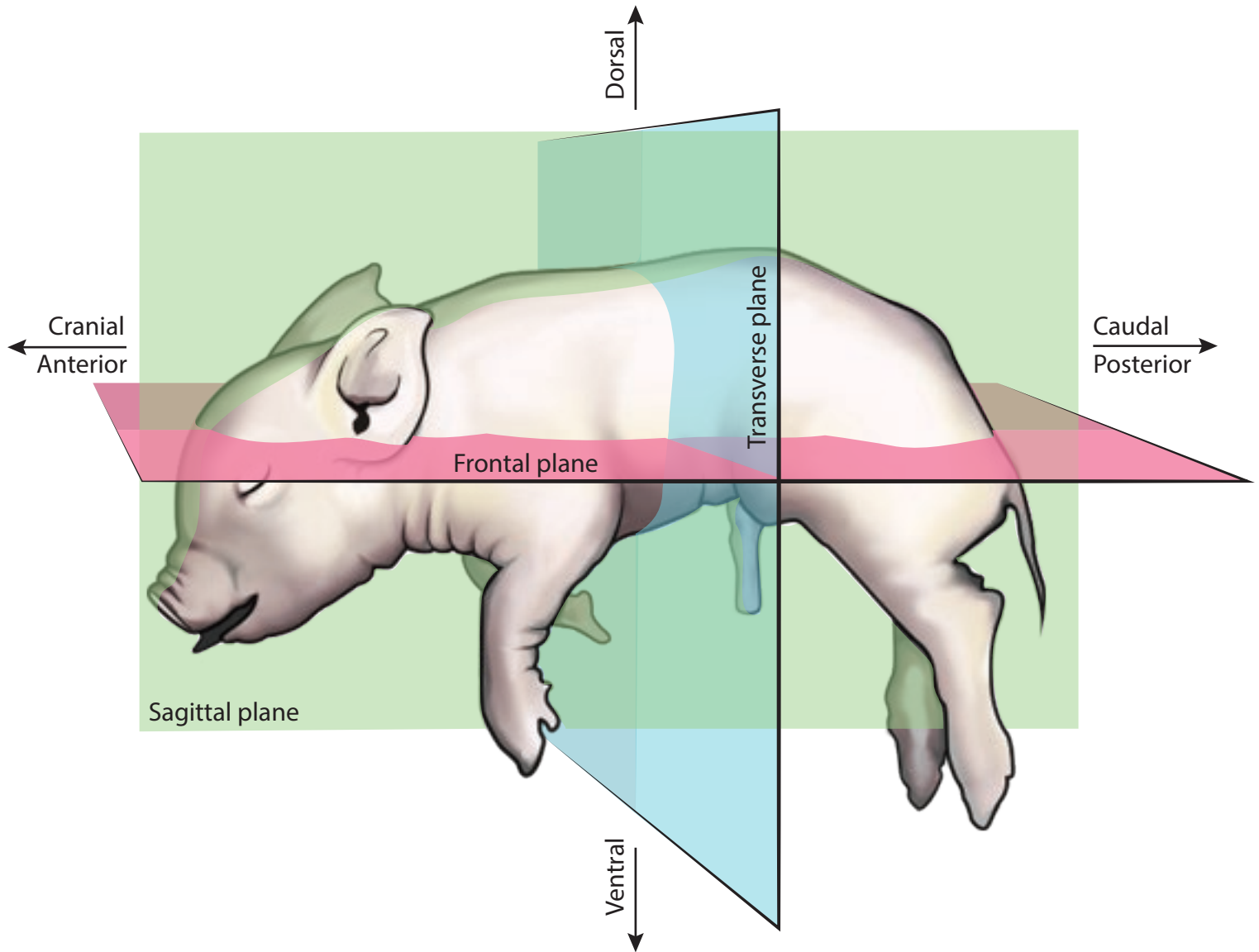

Incisions

1 Gender Key

Male 

Female

Both 



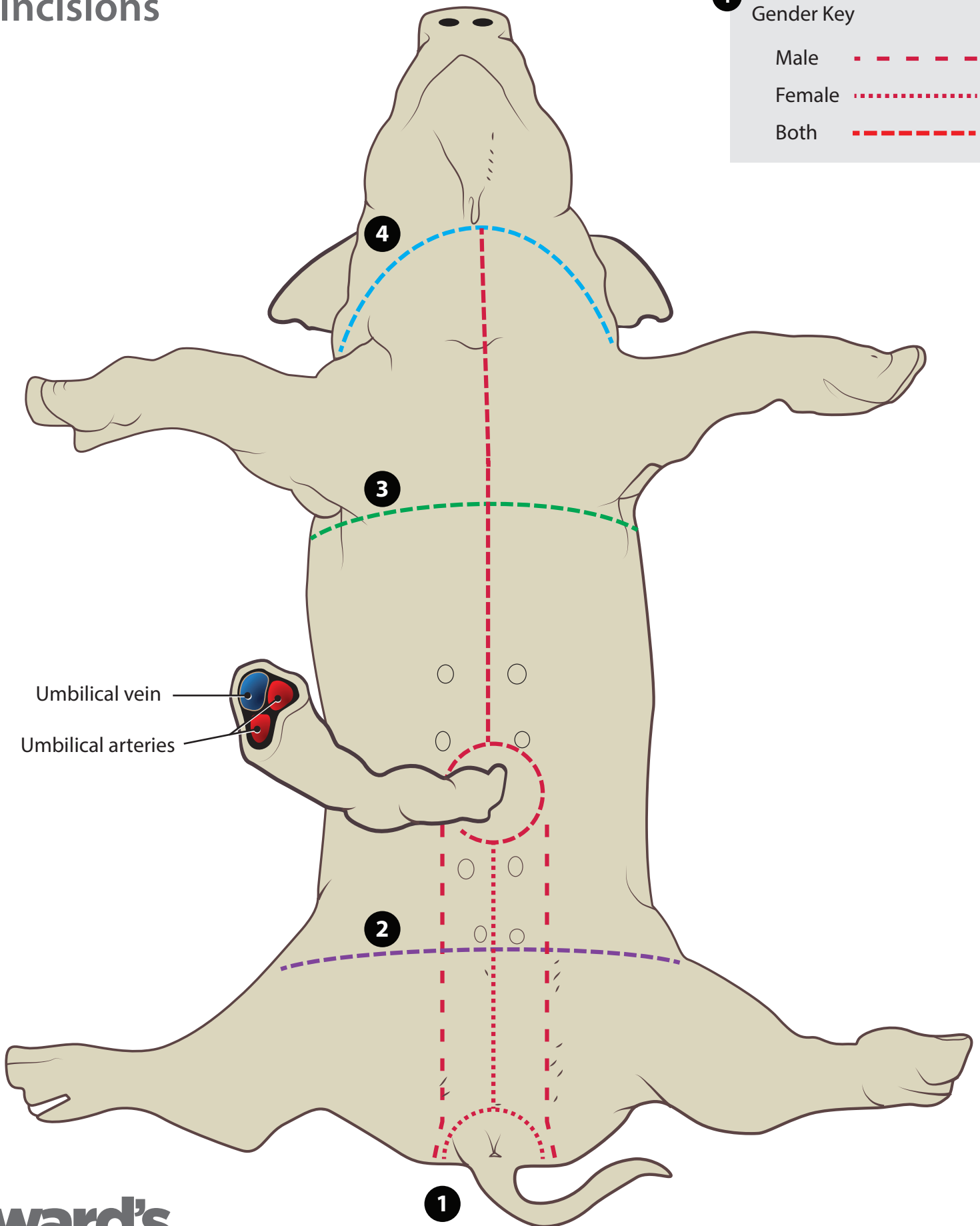

ward's
science+

Internal Organs



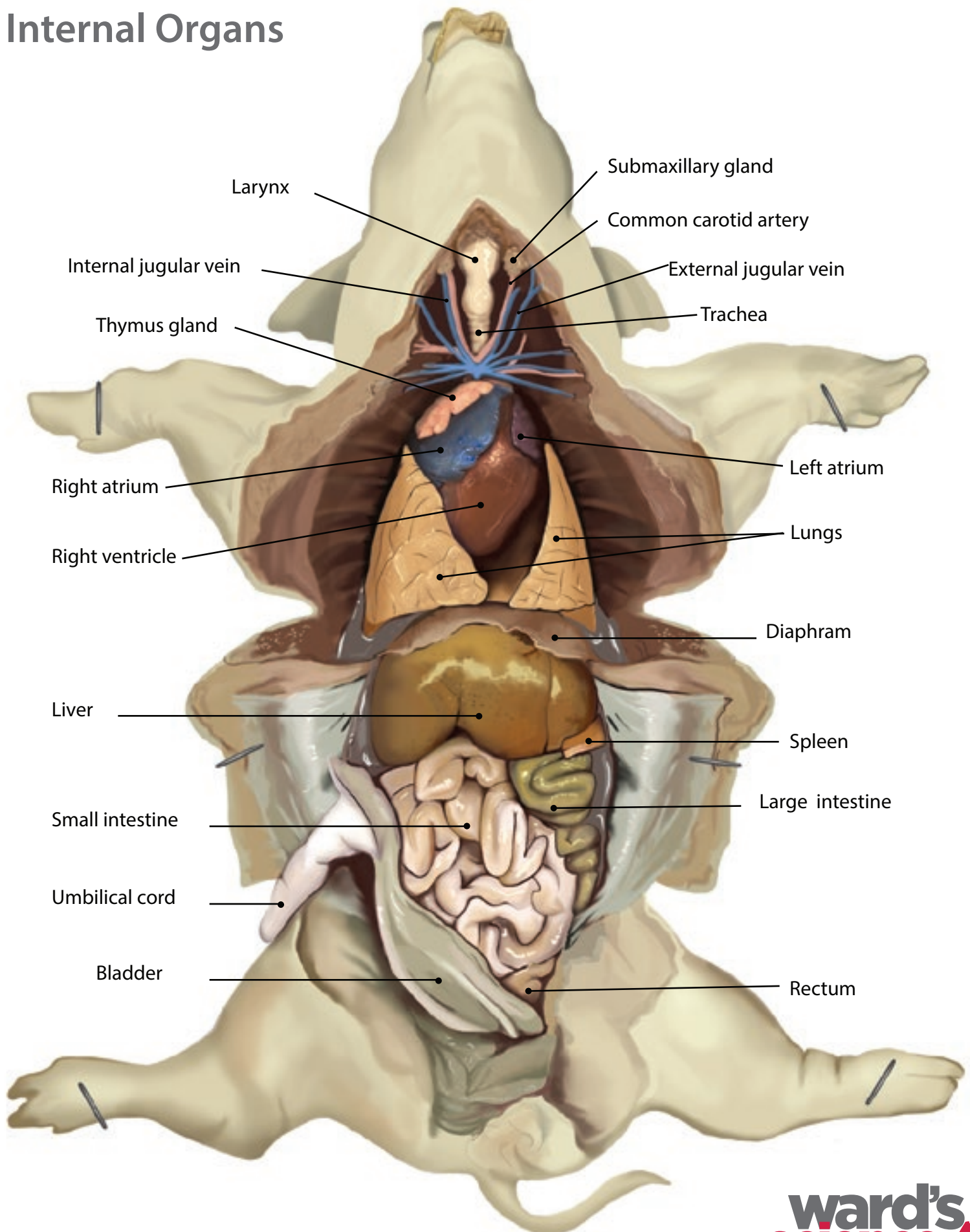

Abdominal Procedure | View the Gallbladder and Stomach

Grasp inferior edge of the liver and flip superiorly to view organs dorsal of the liver.



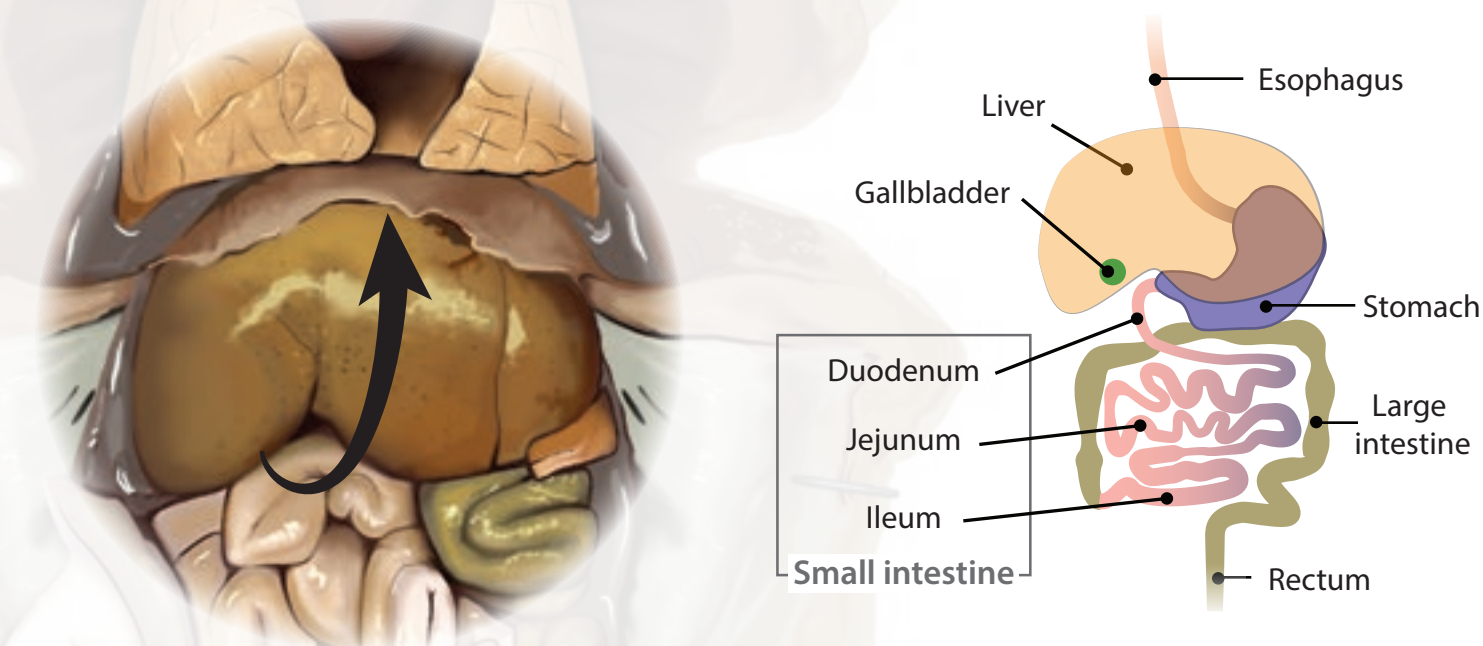

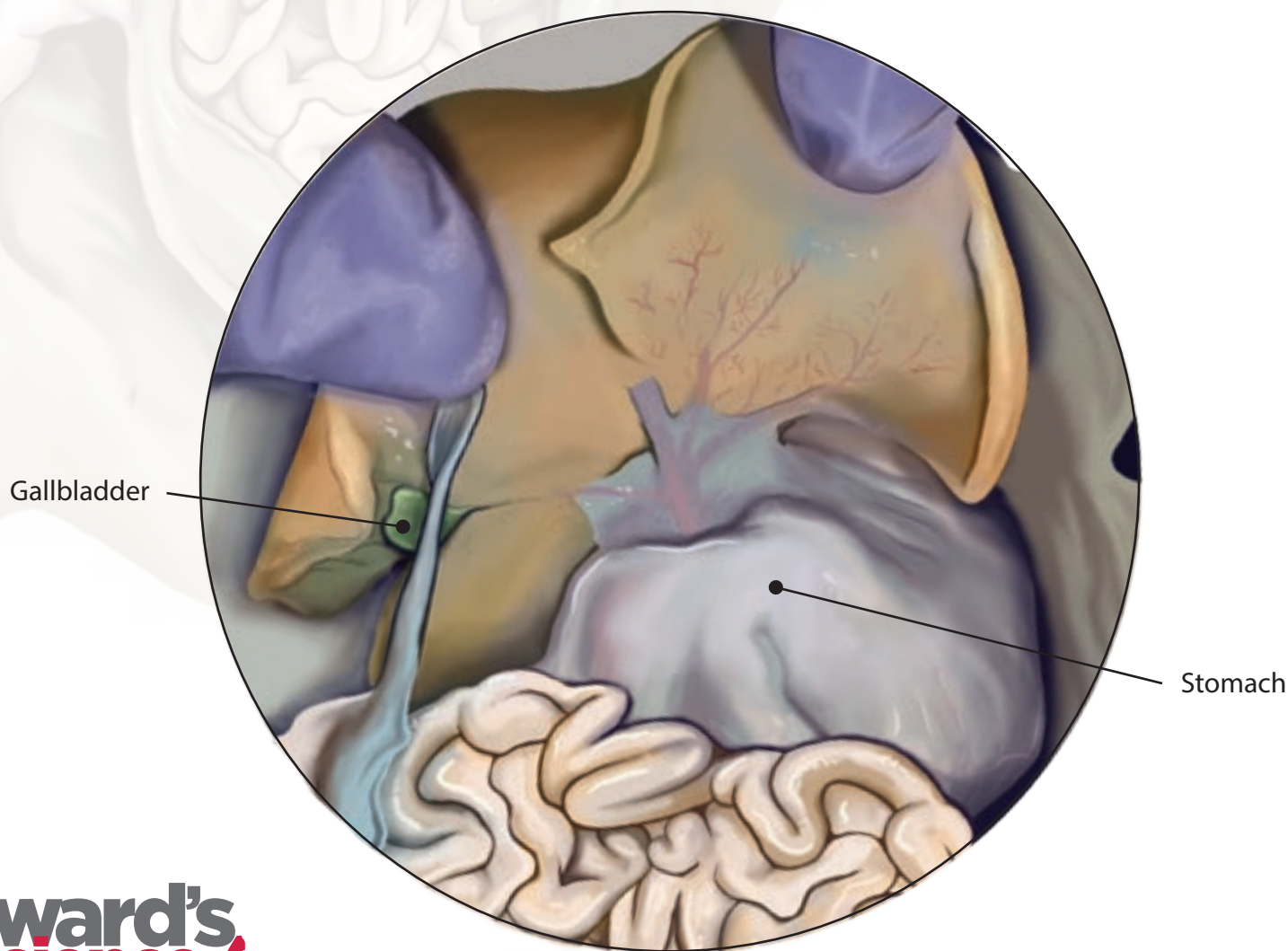

Internal Organs

Underneath Liver



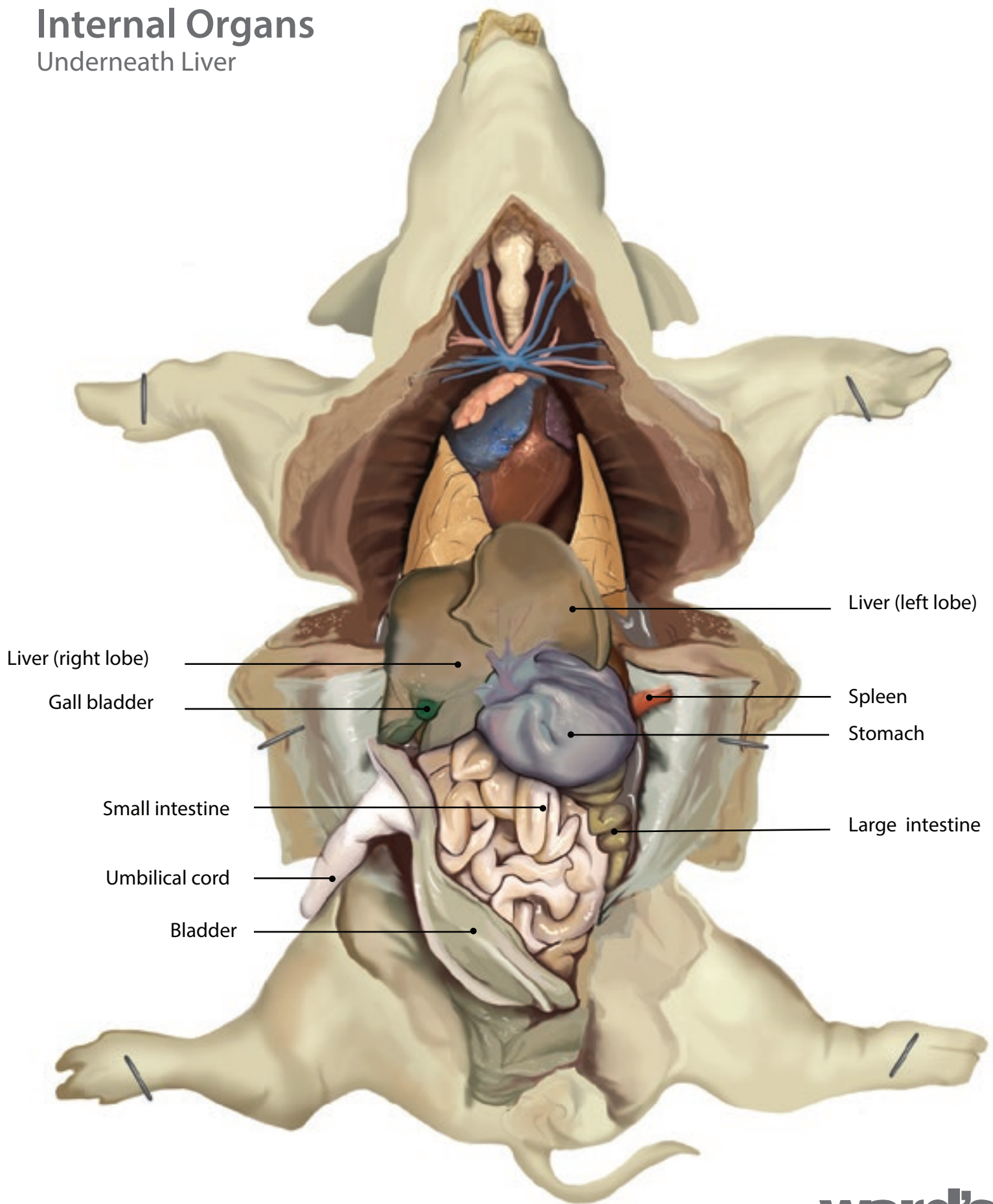

Abdominal Procedure | View the Pancreas and Kidneys

Carefully remove the liver (optional). Grasp the small intestines and carefully pull laterally to reveal the pancreas and kidneys.

Notes

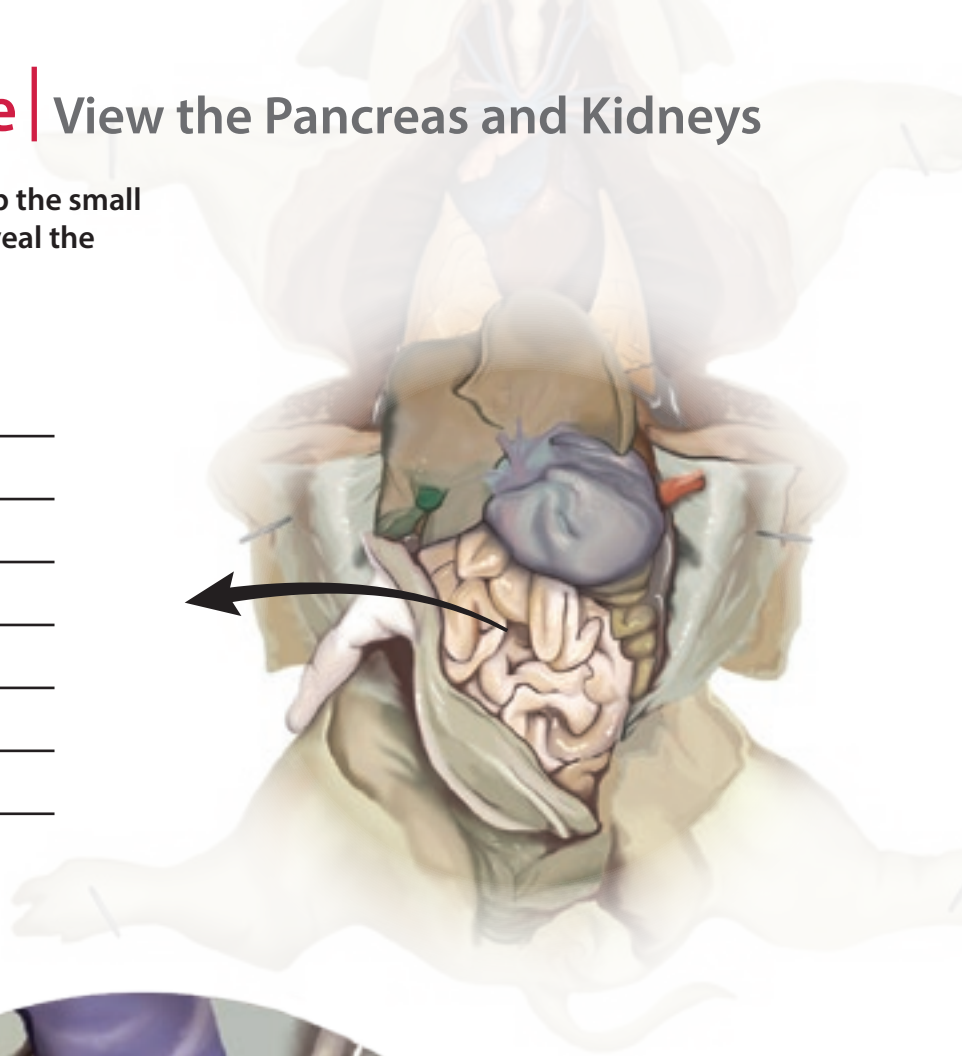

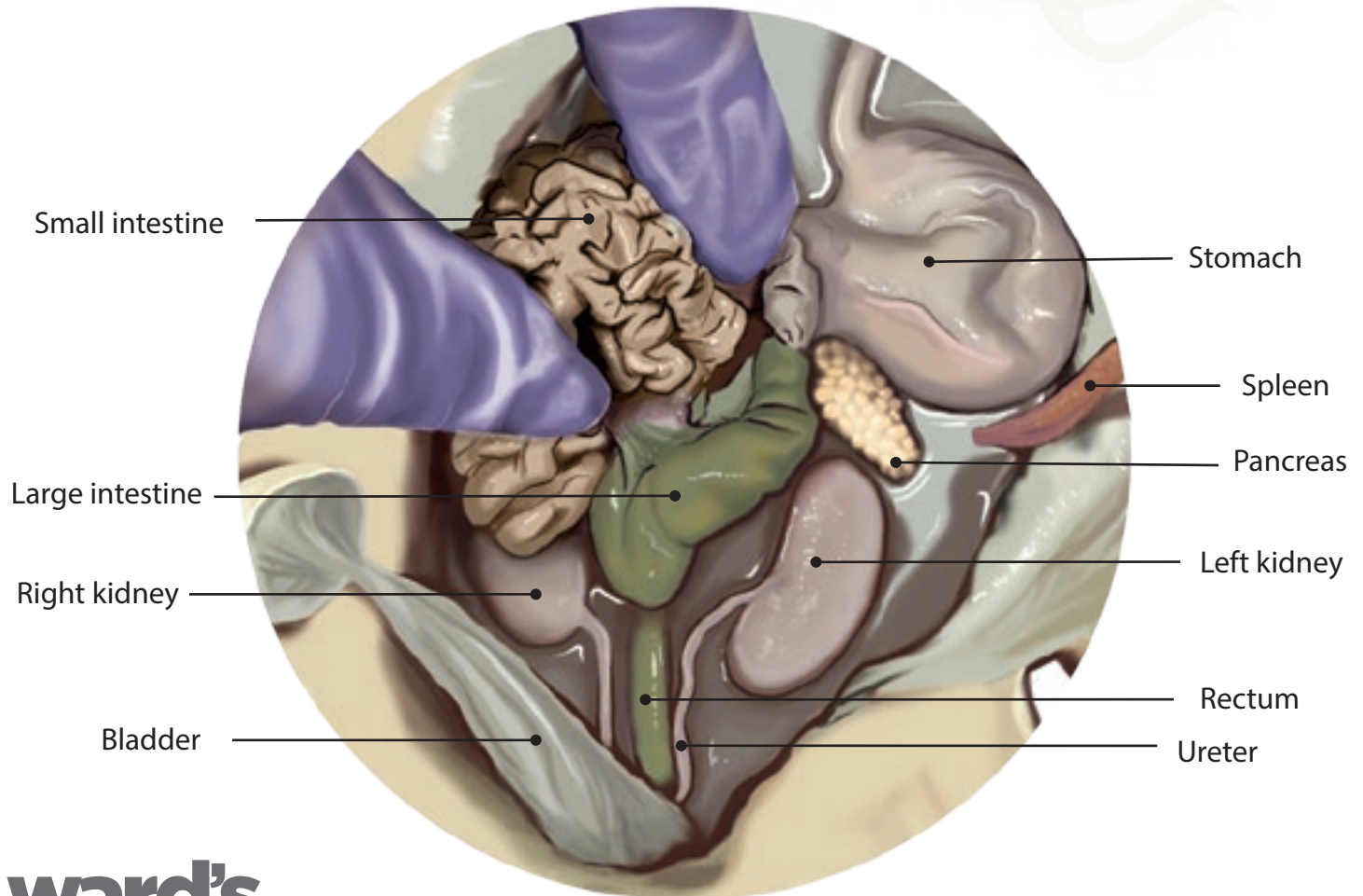

Urogenital System

Female



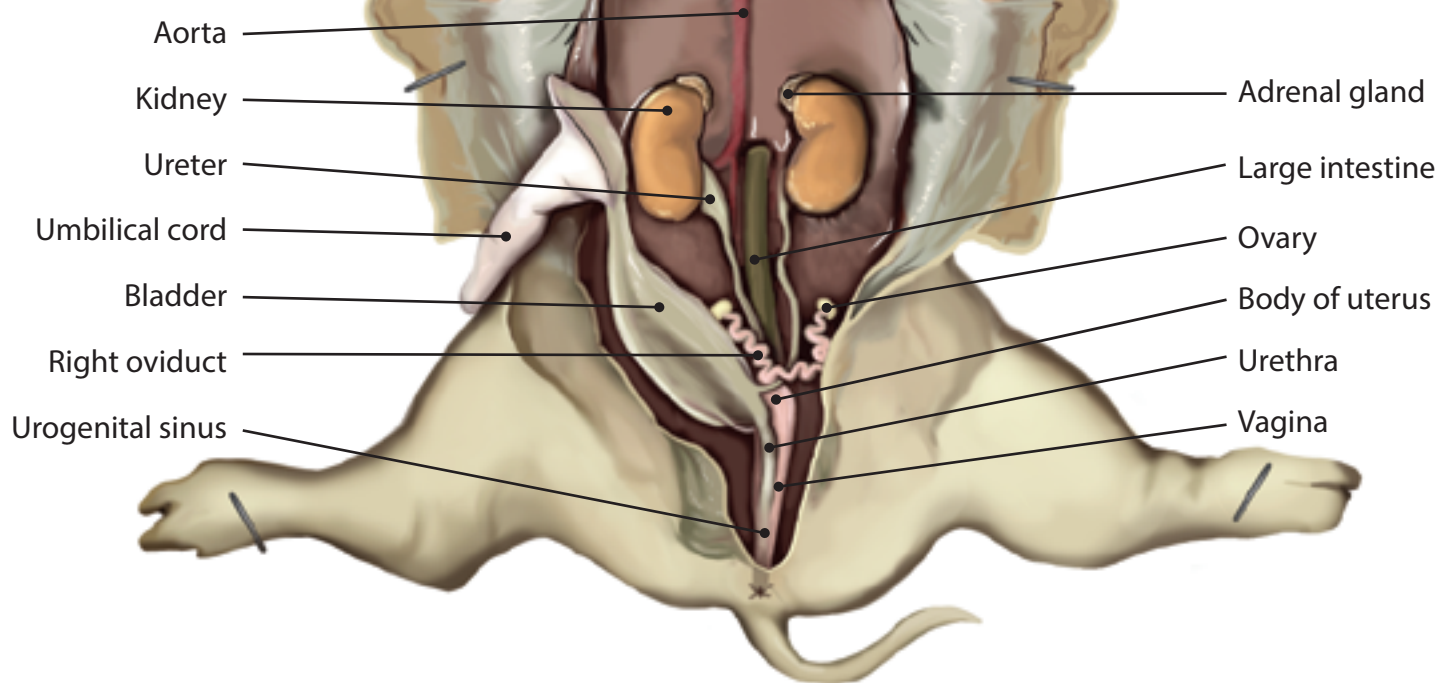

Male



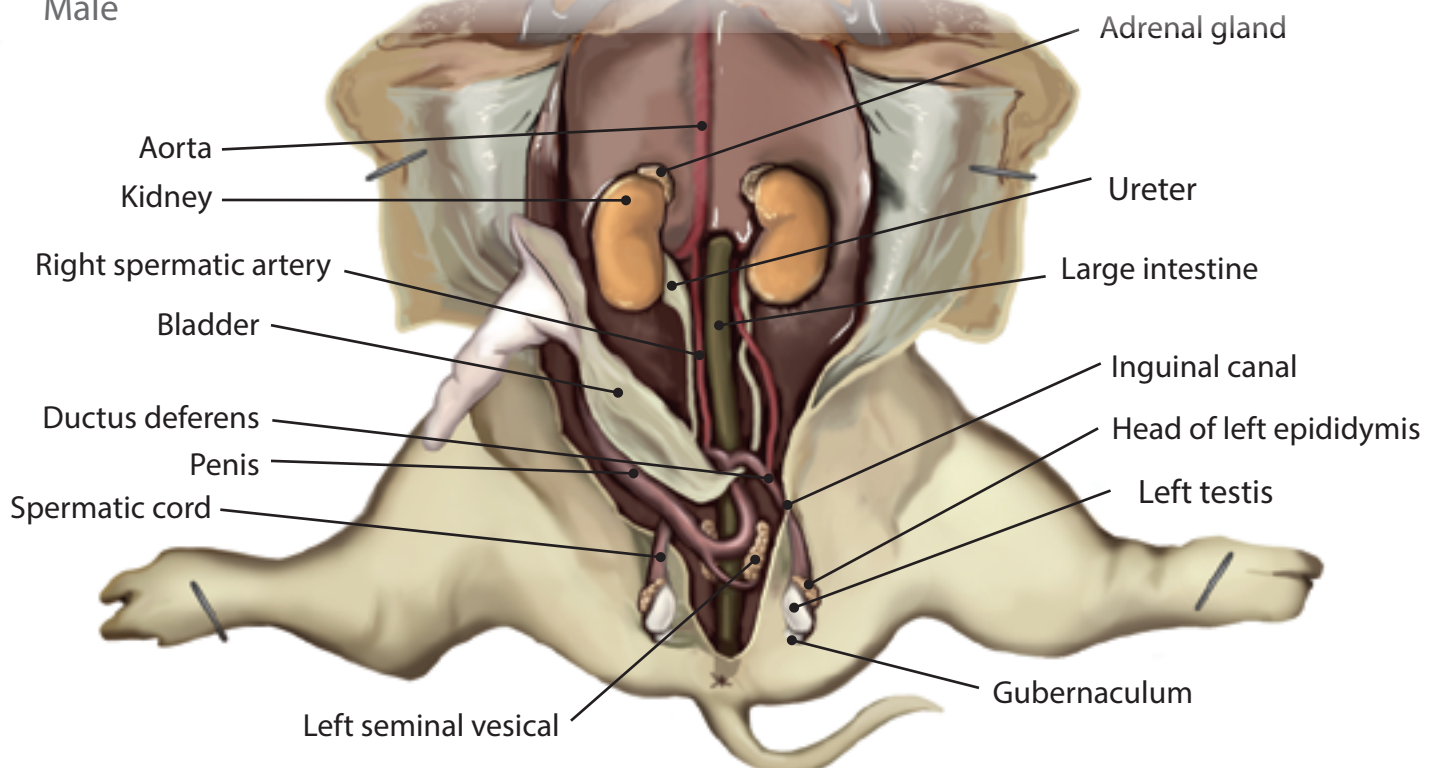

Heart



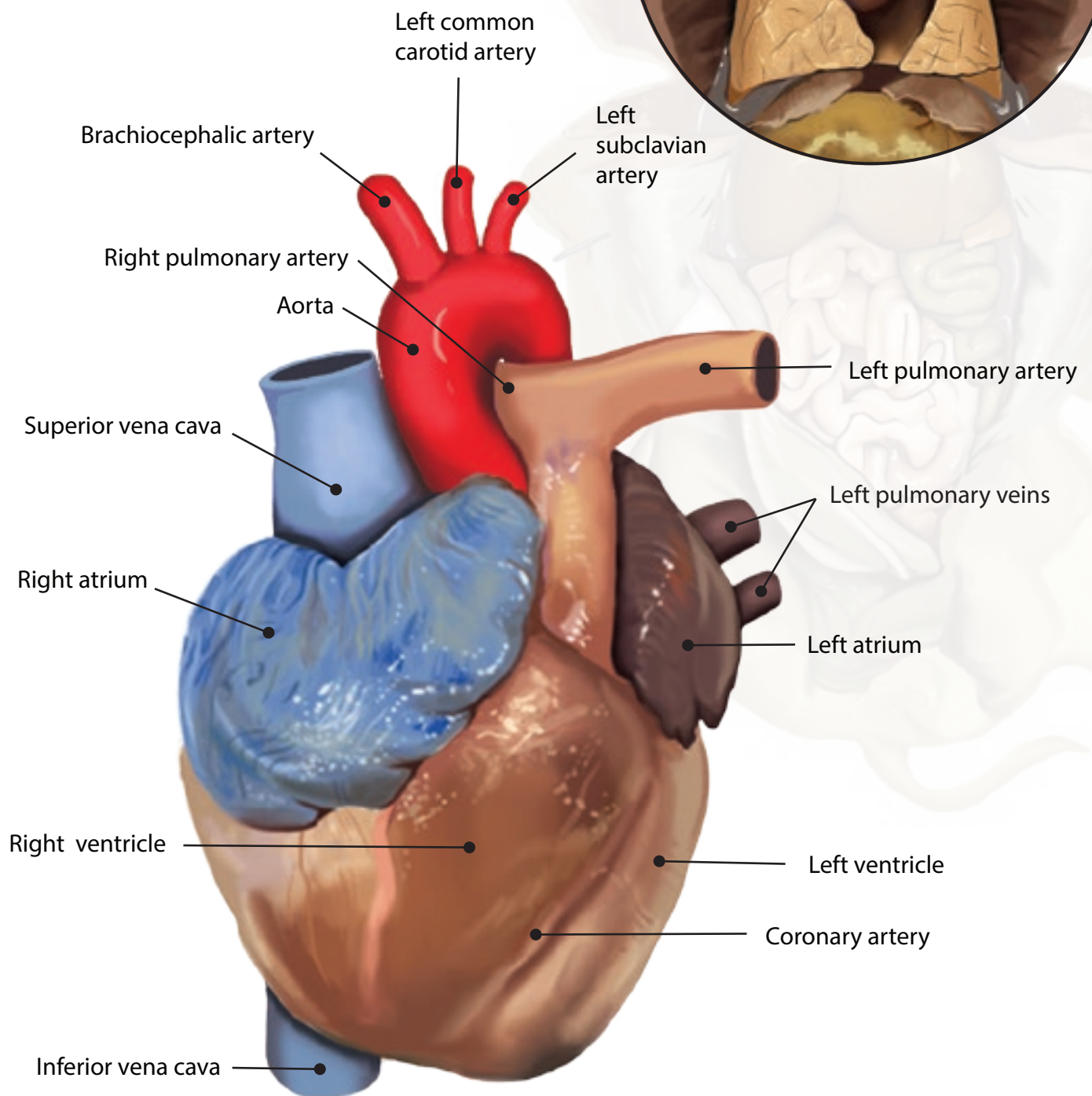

Circulatory System

Arteries and Veins

Arteries



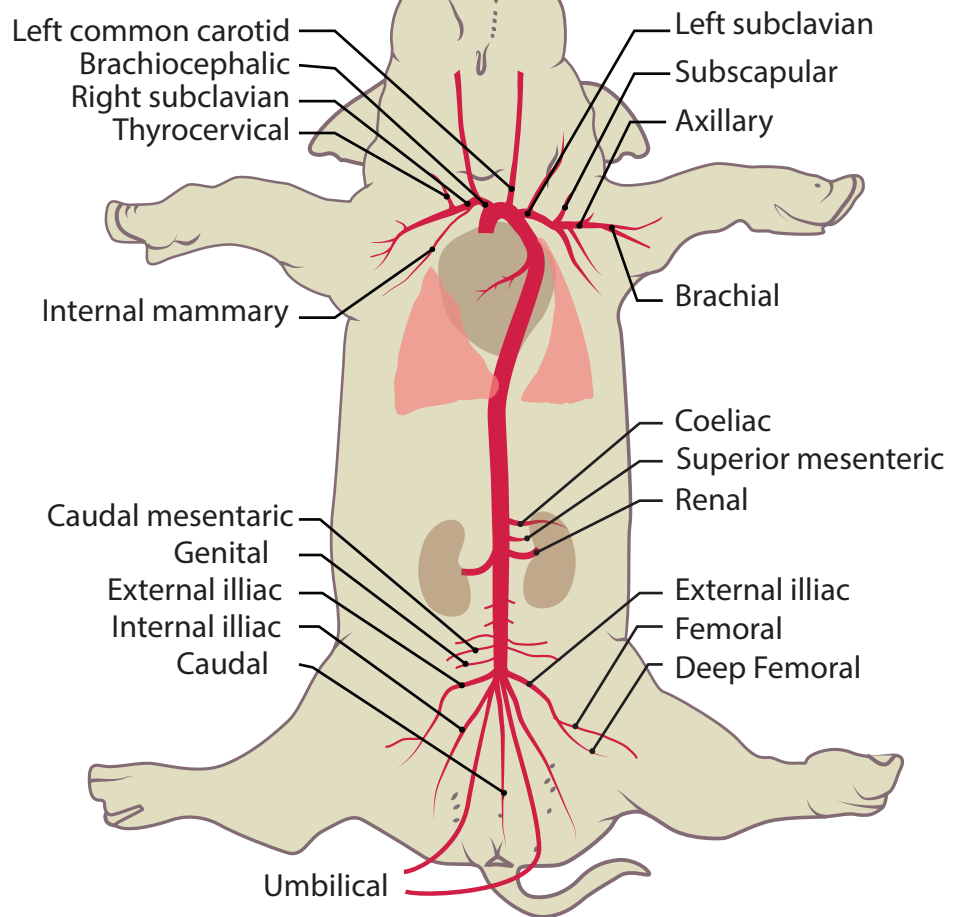

Veins



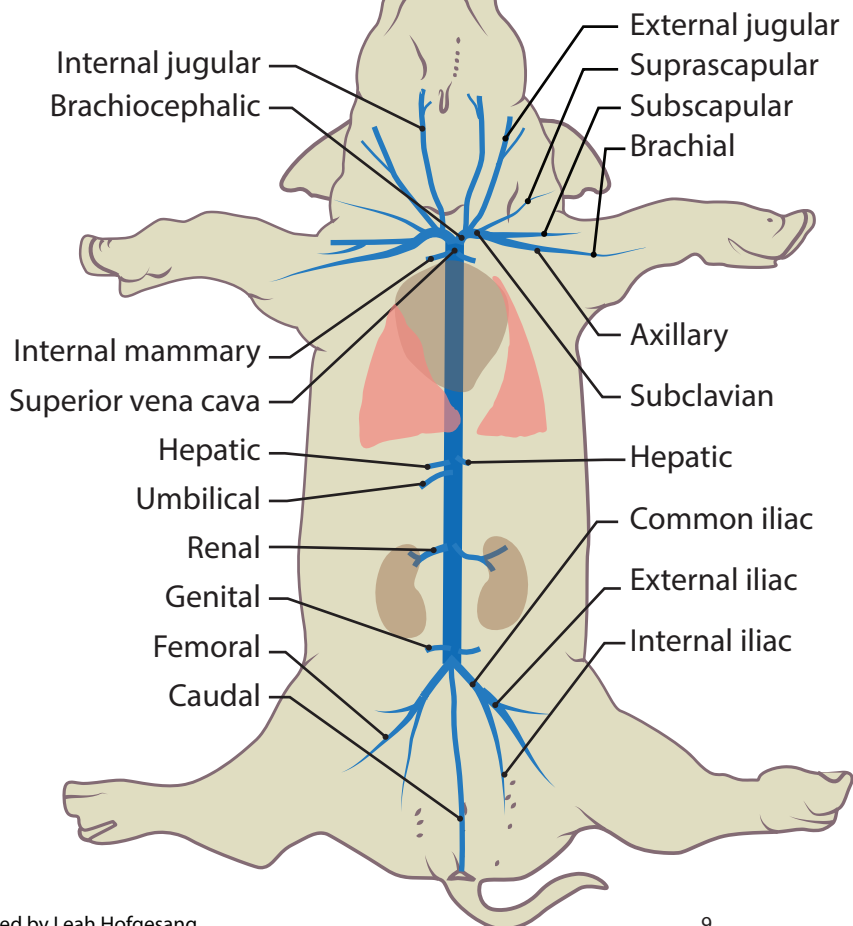

Nervous System



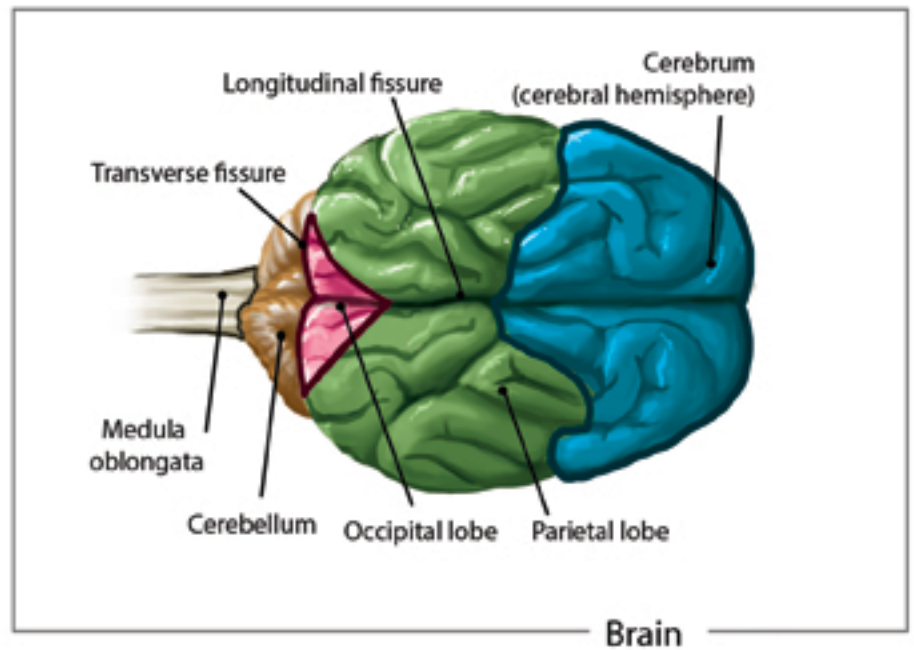

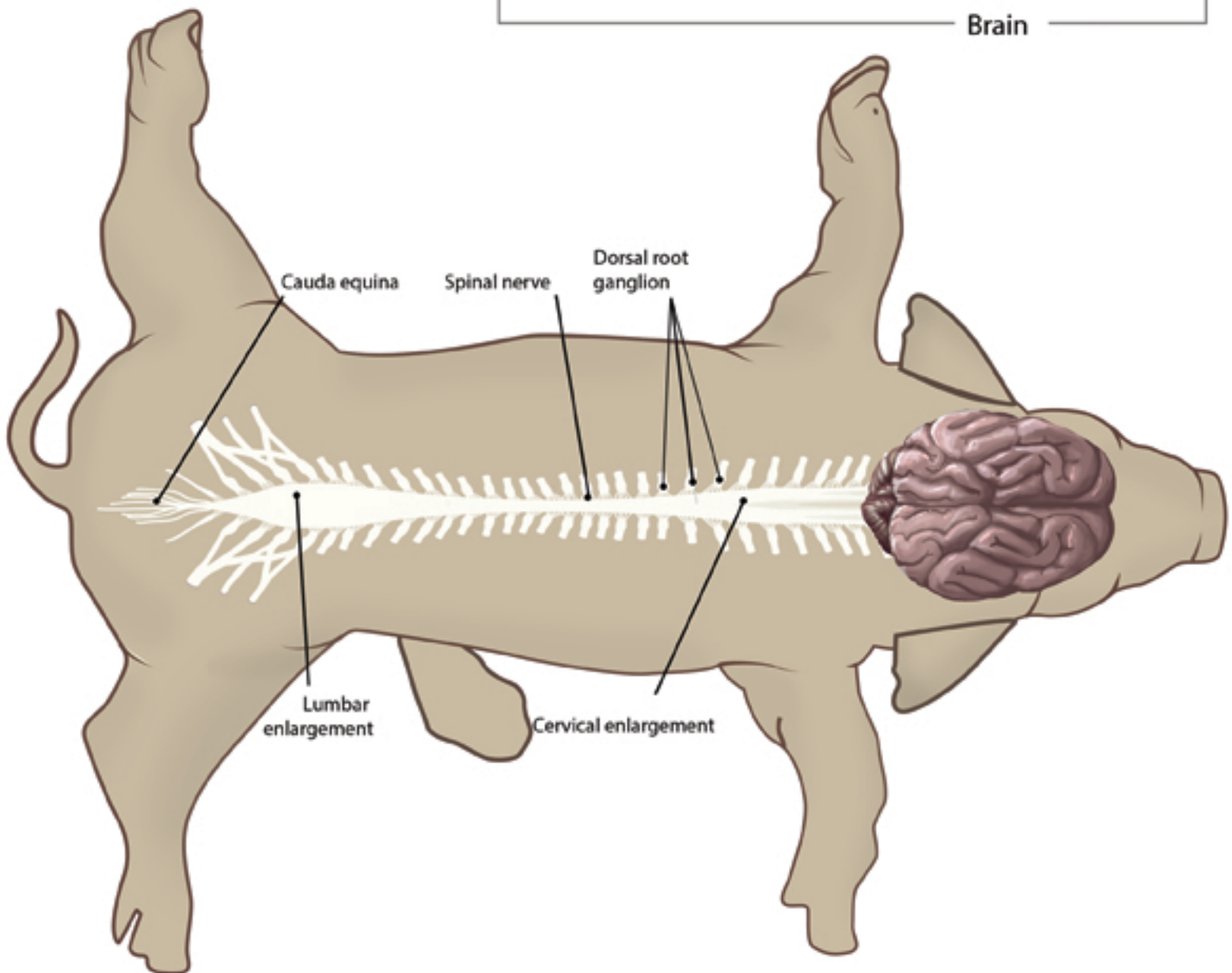

Skeletal System



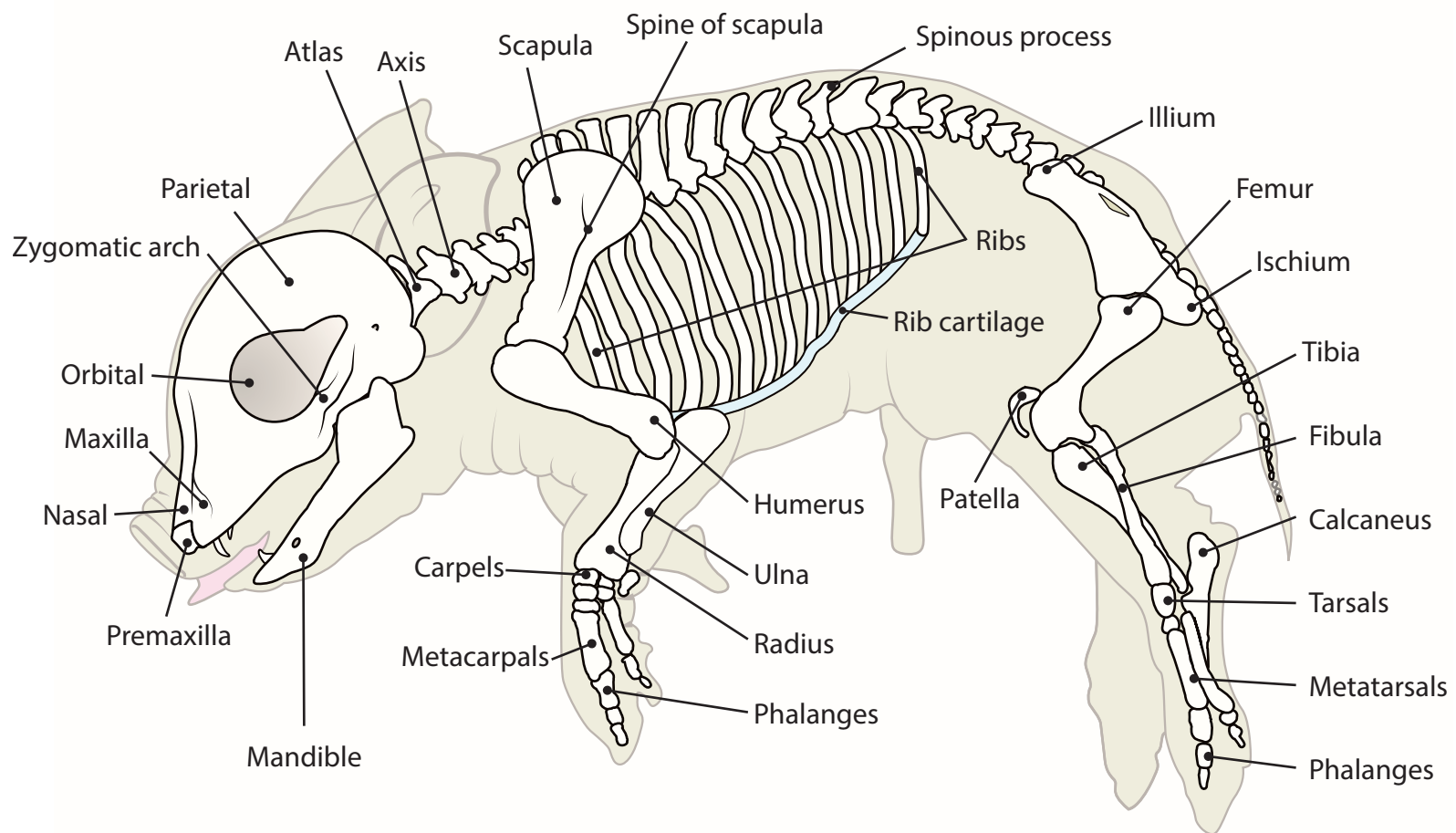

Quiz|Internal Anatomy



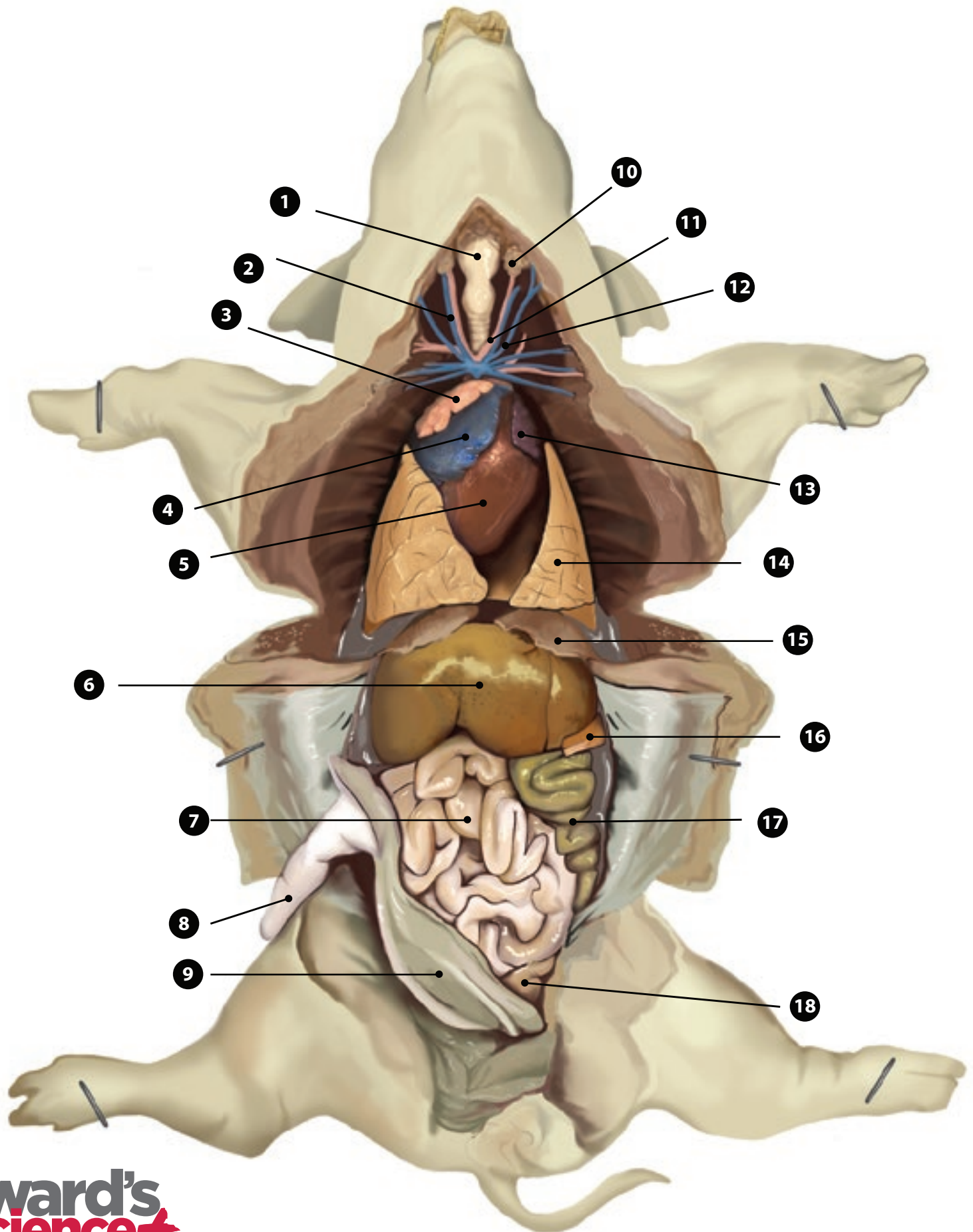

Quiz|Abdominal Organs



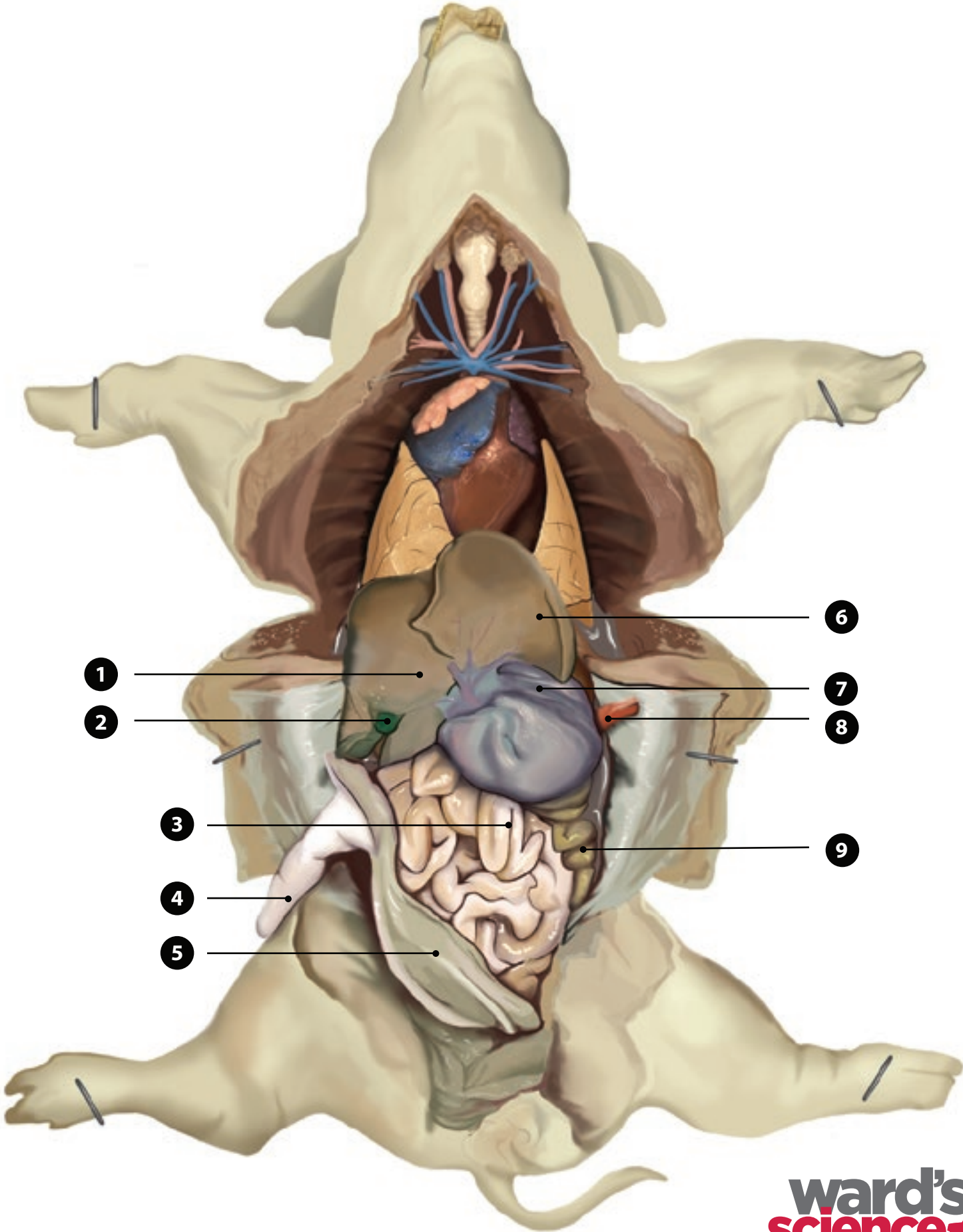

Quiz | Answer Key

Internal Anatomy

1. Larynx
2. Internal jugular vein
3. Thymus gland
4. Right atrium
5. Right ventricle
6. Liver
7. Small intestine
8. Umbilical cord
9. Bladder
10. Submaxillary gland
11. Common carotid artery
12. External jugular vein
13. Left atrium
14. Lungs
15. Diaphragm
16. Spleen
17. Large intestine
18. Rectum

Abdominal Organs

1. Liver (right lobe)
2. Gallbladder
3. Small intestine
4. Umbilical cord
5. Bladder
6. Liver (left lobe)
7. Stomach
8. Spleen
9. Large intestine